## Solitary turban-like skull metastasis in an elderly woman

Mauricio Andrés Uribe-Valencia, Janeth Jurado-Delgado, Carlos Alberto Parra-Marmolejo • Cali (Colombia)

DOI: https://doi.org/10.36104/amc.2021.1991

The patient was an 82-year-old woman with a history of passive smoking and exposure to biomass smoke, as well as a two-year history of a nonpainful, progressively growing mass in the left parietal region of her head, a 10 kg weight loss in three months and a dry cough.

She was admitted to the emergency room due to loss of strength in her right lower limb. A chest CT showed a mass in the right upper lobe of the lung. A transbronchial biopsy revealed an unspecified adenocarcinoma. A brain NMR showed a large, expansive extraaxial lesion involving the left parietal region, affecting the inner table.

It was diagnosed as lung adenocarcinoma with mediastinal involvement and cranial metastasis.

Lung cancer is the most common cause of cancer death and contributes significantly to the burden of disease (1). It is associated with bone metastases in 36% of cases, and cranial metastases in

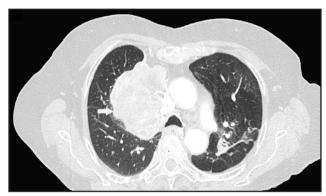

Figure 1. Computerized tomography of the chest with contrast. Mass in the right upper lobe of the lung measuring 8 by 6.4 cm, projected towards the hilum of the lung and mediastinum.

only 3% (2). Lung adenocarcinoma is an exceptionally rare finding in this location, with very few cases described in the literature (3).

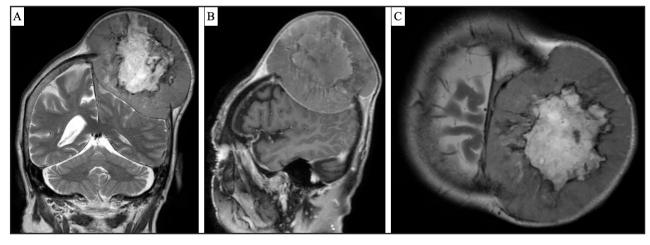

Figure 2. Brain NMR with gadolinium showing a large expansive extra-axial lesion measuring 10.1 by 7.7 by 10.5 cm, involving the left parietal region and affecting the inner table.

A. Coronal view. B. Sagittal view. C. Cross-sectional view.

## References

- Kader, I., Strong, M., & George, M. (2013). Skull destruction from intracranial metastasis arising from pulmonary squamous cell carcinoma: a case report. *Journal* of medical case reports, 7, 28. https://doi.org/10.1186/1752-1947-7-28
- 2. Turner, R. C., Lucke-Wold, B. P., Hwang, R., & Underwood, B. D. (2016).
- Lung cancer metastasis presenting as a solitary skull mass. *Journal of surgical case reports*, 2016(6), rjw116. https://doi.org/10.1093/jscr/rjw116
- 3. Mengoli MC, Rossi G, Tiseo M, et al. 'Turban-like' skull metastasis from pulmonary adenocarcinoma. *Thorax*. 2017;72(8):767-768. doi:10.1136/thoraxjnl-2016-209409

Dres. Mauricio Andrés Uribe-Valencia, Janeth Jurado-Delgado, Carlos Alberto Parra-Marmolejo: Residentes de Geriatría. Universidad del Valle, Hospital Universitario del Valle. Cali (Colombia).

Correspondencia: Dr. Mauricio Andrés Uribe-Valencia. Cali (Colombia). E-Mail: mauricio.uribe@correounivalle.edu.co
Received: 17/VIII/2020 Accepted: 06/IV/2021

